

### **IP Journal of Diagnostic Pathology and Oncology**

### Volume - 6, Issue - 4, Year - 2021 (www.jdpo.org)

IP Journal of Diagnostic Pathology and Oncology (JDPO) open access, peer-reviewed quarterly journal publishing since 2016 and is published under the Khyati Education and Research Foundation (KERF), is registered as a non-profit society (under the society registration act, 1860), Government of India with the vision of various accredited vocational courses in healthcare, education, paramedical, yoga, publication, teaching and research activity, with the aim of faster and better dissemination of knowledge, we will be more...

### Call for paper

We cordially invite faculty, researchers, and scholars to submission of your valuable contribution to our Upcoming issues. It is a double-blind, peer-review, and Open Access (OA) journal and accepts manuscripts as research papers, review articles, case reports, short communication, etc.

### **Manuscript Submission Guidelines**

To submit your manuscript, first-time users click the Register button from the submission portal. If you are already a registered user, log in as an author and post your manuscript for further peer-review process. Manuscripts submitted for consideration and inclusion in upcoming issues must follow https://www.jdpo.org/info/author and be submitted by 2025-02-02.

### **Submit Manuscript**

### **Advertisement**

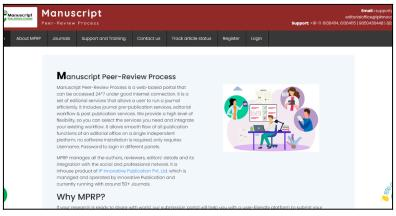

### **CONTENTS**

#### **Editor Desk:**

### From the Editor-in-Chief's Desk

Nitesh Mohan

### **Original Article:**

Histopathological spectrum of nonneoplastic lesions of large intestine- A three year study 253-258

Arti Rameshrao Anvikar, Leena Shrikant Salunke, Alka Vikas Gosavi, Priyanka Santosh Palve

# Clinicopathological study of lesions of nasal cavity and paranasal sinuses- A two year study 259-266

Shivaji Dadarao Birare, Ankita Sunil Chaudhari

Morphological spectrum of salivary gland tumors with special reference to mucin stains 267-271 Faeeza Begum, Shaista Choudhary

### Plasmacytoma of the mandible: A diagnostic conundrum 272-277

Jaydeep N Pol, Dipti B Patil, Sharad S Desai, Adnan B Calcuttawala

# Role of solid phase immunoassay as a screening test for antinuclear antibody - A comparative analysis on Indian population 278-282

Samrat Bordoloi, Sharath Kumar, Jayaram Iyenger, Nagaraj S, Yatish G C, Sangitha Sathyamurthy, Kavitha MP

# Clinicopathological study of male breast lesion at a tertiary care in western India (Maharashtra) 283-286

Manish J Gaikwad, Kalpana Baliram Rathod, Anita Chaudhari, Leena A Nakate

# Correlation of absolute eosinophil count, nasal smear eosinophilia and serum IgE levels in allergic rhinitis 287-290

Shruthi Gowthami M R

# A histopathological study of unusual findings in appendectomy specimens in a tertiary care hospital of Andhra Pradesh 291-294

Srinivasulu Kande, Boddu Penchala Prasanna, Sushma Chandulee Kancharla, Suneetha Kona

### Histopathological study of benign breast lesions 295-300

R Poojasree, M Anil Kumar, A Hareesh Kumar, T Nagachandana, M Janaki

# Spectrum of soft tissue lesions in upper and lower extremities on fine needle aspiration cytology: A three years' experience from Western Indian population 301-306

Vaishali P Gaikwad, Sneha Sisodiya, Leena Naik

### **Case Report:**

# Undifferentiated carcinoma with osteoclastic giant cells of pancreas: Case report and brief literature review 307-310

Jyoti Parag Dekate, Manjula V Kelkeri, Gowri Garudadri

# Type I cutaneous meningioma of dorsal thoracic spine (Rudimentary Meningocele): A rare entity at an unusual site 311-315

Mamta V Kripalani, Rakhi V Jagdale, Jaydeep N Pol, Sachin J Patil, Santosh S Kullolli

### Follicular cholecystitis with cholelithiasis - A diagnostic pitfall 316-318

Neha M Bhosale, Mahendra Atmaram Patil, Vaishali J Pol, Jaydeep N Pol\*

### Lip Lumps Need not be mucocele 319-321

P.S. Muthu Subramanian, P Jayaganesh

### The missing umbilical artery - A case report 322-324

Priyatharsini Pari, Bharathi U, Pradha Velu, Sowndaravel S

# Colonic ganglioneuromatous polyposis in a 6-year-old girl - A case report and review of literature 325-327

G. Sathibai Panicker, Reshma M\*, Reeba Mary Issac

### Fibrosarcoma in occipital region: A rare case presentation 328-330

Rohit Sharma, Sufian Zaheer, Sunil Ranga

### Myeloproliferative neoplasm related nephropathy 331-333

Biji K Aravind, Dhanya P G, Jojo Pullockara, Deepak Charles

### **Advertisement**

