

IP Journal of Diagnostic Pathology and Oncology

Volume - 5, Issue - 1, Year - 2020 (www.jdpo.org)

IP Journal of Diagnostic Pathology and Oncology (JDPO) open access, peer-reviewed quarterly journal publishing since 2016 and is published under the Khyati Education and Research Foundation (KERF), is registered as a non-profit society (under the society registration act, 1860), Government of India with the vision of various accredited vocational courses in healthcare, education, paramedical, yoga, publication, teaching and research activity, with the aim of faster and better dissemination of knowledge, we will be more...

Call for paper

We cordially invite faculty, researchers, and scholars to submission of your valuable contribution to our Upcoming issues. It is a double-blind, peer-review, and Open Access (OA) journal and accepts manuscripts as research papers, review articles, case reports, short communication, etc.

Manuscript Submission Guidelines

To submit your manuscript, first-time users click the Register button from the submission portal. If you are already a registered user, log in as an author and post your manuscript for further peer-review process. Manuscripts submitted for consideration and inclusion in upcoming issues must follow https://www.jdpo.org/info/author and be submitted by 2025-02-02.

Submit Manuscript

Advertisement

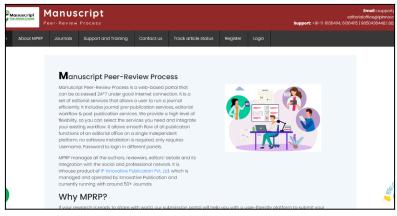

CONTENTS

Review Article:

Primary neuroendocrine tumors of the gall bladder: Morphology with corroborative immunohistochemistry is the key to diagnosis 1-8

Mona Bargotya, Ankita Mehta, Ashish Sachan

Original Article:

Survival analysis of triple negative breast cancer patients treated with Anthracycline based chemotherapy: A Retrospective Study from Central part of India 9-12

Abhishek Shrivastava, Dheerendra Kumar Sachan, Ruchita Sachan, Varsha Mandloi

Assessment of Dysphagia and pain intensity among patients undergoing chemoradiotherapy: A comparative study among laser and control group 13-17

Shantaling Nigudgi, Donald Fernandes

Histopathological study of crossing vessels an associated finding or cause in pelviureteric junction obstruction 18-24

Dupinder Kaur, Gurunaam Singh

Spectrum of neoplastic and non neoplastic skin lesions: A histopathological institutional study 25-29

Deepthi K.N, Shilpa Karamchedu, Saritha G

Clinico-pathological co-relation using various immuno-histochemistry markers likeER, PR, HER-2 NEU, CK5/6, EGFR, KI-67 in carcinoma breast 30-34

Gyanendra S Mittal, Suraj Manjunath, B. Niranjan Naik, Sanjay Deb

Null:

Cytogenetic abnormalities and clinical presentation in down syndrome patients 35-39

Aaishwarya Dilip Dhabe, Harsha Hemant Jaykar, Ravindra C. Nimbargi

Original Article:

Spectrum of leukemia at tertiary care hospital 40-43

Kalpana B Rathod, Deepak G Kulkarni, Leena Nakate

Cytorich fixative system- A new modality in haemorrhagic fine needle aspiration smears 44-47 Manju Kumari, Mukul Singh, Tanmay Patel

Comparative Analysis of "Screening vs Modified "APTT based activated protein C resistance (APCR) assay in the diagnosis of Factor V leiden mutation 48-52

Mirza Asif Baig

Motivating and deterring factors for repeat blood donation among donors of blood bank 53-56 Mourouguessine Vimal, Bhuvana J, Anandabaskar Nishanthi

The histopathological approach to granulomatous skin lesions 57-62

Venus Khanna, Nidhi Goel

Null:

Impact of intervention on various quality indicators (turn around time and six sigma) in

hematology laboratory 63-68

Shanmugasamy K, Anandraj Vaithy, Venkat Ragavan, Sowmya S, Sumaty S

Original Article:

Surgical pathology of whipple pancreaticoduodenectomy: A 3-year experience at a tertiary cancer care center of marathwada region of India 69-78

Hemant R Kokandakar, Rakesh Kumar Ajmera, Syeda Muneza, Somesh Nilkanth, Ajay Boralkar, Anagha Varudkar

Tuberculosis is still the leading cause of cervical lymphadenopathy-results of a fnac analysis in a tertiary care hospital 79-82

Praba V, Sharmila G

Correlation of number of mast cells and thickness of submucosal nerve fibers in mesenteric and antimesenteric halves of the doughnut biopsy in hirschsprung's disease 83-86

Shashidhara T S, Sreelakshmi K, Dayananda S Biligi

Renal cell carcinoma with IVC tumour thrombus: A study of clinico-pathological outcomes 87-92 Sujata Tripathi, Amit Kumar Mishra, Vijay C Popat, Dipak Thorve

Diagnostic role of FNAC in head and neck lesions: A prospective study 93-98

Nazia Sheikh, Sumatul Khurshid, Altaf Malik, Rahil Muzzafar

Case Report:

Scrotal Calcinosis mimicking malignancy - A rare case presentation 99-101

Kafil Akhtar, Sumbul Warsi, Atia Z Rab, Rana K Sherwani

Warty dyskeratoma; A rare entity with involvement of multiple adjoining follicles 102-103

Neetu Bala, Neelam Gupta, Neha Singh, Girish Nandan, Mandeep Sachdeva

Primary osteosarcoma of breast: A rare case report 104-107

Nirmal Daniel, Anandraj Vaithy, Shanmugasamy, S Sowmya

Primitive neuroectodermal tumor (PNET)/Ewing sarcoma of kidney: A rare case report of three cases 108-111

Anitha Padmanabhan, Rucha K Kanhe, Nitin M Gadgil

An unusual presentation of De-novo Histoid leprosy clinically mimicking as neurofibromatosis 112-113

Savreet Pal Singh, Anchal Bhola, Neelam Gupta, Avnika Jasuja, Mehak Kashyap

Primary retroperitoneal malignant mixed Mullerian tumour: A rare case report 114-117

Minnu Sibby, Kathirvelu Shanmugasamy, Anandraj V Krishnamurthy, Sowmya Srinivasan

A rare case of bilateral mucinous cystadenocarcinoma of ovary mimicking endometriotic ovarian cyst on radiology 118-120

Suman Saurabh Gupta, Sunita B Patil, Suchita V Deshmukh, Seema. S More

Advertisement

