

IP Journal of Diagnostic Pathology and Oncology

Volume - 4, Issue - 2, Year - 2019 (www.jdpo.org)

IP Journal of Diagnostic Pathology and Oncology (JDPO) open access, peer-reviewed quarterly journal publishing since 2016 and is published under the Khyati Education and Research Foundation (KERF), is registered as a non-profit society (under the society registration act, 1860), Government of India with the vision of various accredited vocational courses in healthcare, education, paramedical, yoga, publication, teaching and research activity, with the aim of faster and better dissemination of knowledge, we will be more...

Call for paper

We cordially invite faculty, researchers, and scholars to submission of your valuable contribution to our Upcoming issues. It is a double-blind, peer-review, and Open Access (OA) journal and accepts manuscripts as research papers, review articles, case reports, short communication, etc.

Manuscript Submission Guidelines

To submit your manuscript, first-time users click the Register button from the submission portal. If you are already a registered user, log in as an author and post your manuscript for further peer-review process. Manuscripts submitted for consideration and inclusion in upcoming issues must follow https://www.jdpo.org/info/author and be submitted by 2025-02-02.



Advertisement

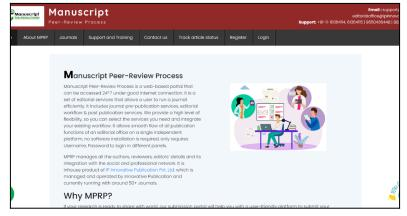

CONTENTS

Original Article:

Correlation of serum CA-125 with histopathological findings in ovarian tumors 81-85 *Anurag Prakash, Hema Pant, Ruchee Khandelwal, Surbhi Pandey*

Biphasic cell patterns of salivary gland tumors in a tertiary care hospital 86-91 Aneesha Asok Kumar, Rakshitha H.B, Nanda Kishore Alva, Sharon Roshin Reginald

Study of histopathological patterns of thyroid lesions in rural medical college 92-100 *Piyush Prakash Narkhede, Tooba Fatima, Kashinath S. Bhople*

Histopathology of cervical lesions and their association with biomarker Ki-67 101-106 *Ragini Patel, Supriya B. R, Ajit Patel, Manisha Patel*

Assessment of lipid profile levels of chickens (Gallus gallus domestica) exposed to factory sites in Nnewi, Anambra State, South Eastern Nigeria 107-109

A.N. Okpogba, A.K. Amah, E.C. Ogbodo, F.N. Ujowundu, O.B. Odeghe, R.A Analike, U.K. Amah, V.N. Oguak

To evaluate prevalence of anemia in hypothyroid patients 110-113

Sai Akhila Peraka, Saritha Karre, Swarupa Ravuri, Chandra Kumar Shanmugam

Role of p63 immunohistochemistry in diagnosing Salivary gland neoplasms 114-120

Aneesha Asok Kumar, Rakshitha HB, Nanda Kishore Alva, Sharon Roshin Reginald

Hemophagocytic Syndrome: Experience in a tertiary care centre 121-124

Amit Nisal, Kaushal Patel, Anjali Kelkar, Ravindra Nimbargi

Tumor budding in invasive carcinoma of breast of No Special Type (NST): Value as a prognostic factor 125-129

Inuganti Venkata Renuka, K. Madhavi, P. Premalatha, PAV Krishnamacharyulu, R.Vaishnavi

Cervical Lymphadenopathy: A Histomorphological study at a Tertiary care hospital 130-133

Sujatha R, Jaishree T, Neetha R, Manjunatha YA

Null:

Histopathological spectrum of neoplastic tumours of female reproductive system -A two year study in a rural tertiary care centre in India 134-137

Nikhilesh Kumar, Megha Bansal, Honey Bhasker Sharma, Monika Gupta, Poornima Mishra

Original Article:

Comparison of nitric oxide levels in patients undergoing surgery in absence and deliverance of blood transfusion in association with hemoglobin 138-140

Ragini Singh, Veena Singh Ghalaut, Seema Lekhwani, Isha Malik, Vaibhav Vishal

Null:

Sehgal's index in screening of beta thalassemia trait in comparison with mentzer's index in peadiatric age group 141-142

Shaista Choudhary, Jaydeep G.L

Original Article:

Utility of cytology in head and neck pathology- A one year study 143-147

Rajashree J Ingin, Geetanjali, Siddaganga S M

Case Report:

A rare vascular lesion of the breast 148-150 Durga Devi S, Jayaganesh P

Pedunculated lipoma of palate - A case study 151-152

Ashwini Dhananjay Mane Patil, Sushant Narayan Mohite, Prashant Shivaji Mane

Darier's Disease: A rare genodermatosis 153-155

Divya V, Sudha V

Primitive neuroectodermal tumor of spine - A case report 156-158

Radhika C. Sasturkar, Amaresh Deginal, Prabhu M. H

Advertisement

