

Content available at: <https://www.ipinnovative.com/open-access-journals>

IP Journal of Diagnostic Pathology and Oncology

Journal homepage: <https://www.jdpo.org/>

Case Report

Giant cell rich variant of extraskeletal osteosarcoma: A rare case report

Sebina Asmi A T^{1*}, P S Jayalakshmy², Aysha Shaheeda¹

¹Dept. of Pathology, Kerala University of Health Sciences (KUHS), Thrissur, Kerala, India

²Muslim Educational Society (MES) Medical College affiliated with the Kerala University of Health Sciences, Malappuram, Kerala, India



ARTICLE INFO

Article history:

Received 07-08-2024

Accepted 05-09-2024

Available online 28-09-2024

Keywords:

Extraskeletal osteosarcoma

Giant cell rich variant

Subcutaneous plane

ABSTRACT

Extraskeletal osteosarcoma (ESOS) is an aggressive malignant tumour, producing neoplastic osteoid without attachment to the bone or periosteum. It can occur anywhere in the body including soft tissue, mesentery and retroperitoneum. It accounts for less than 1% of all soft tissue sarcomas. Subcutaneous ESOS and Giant cell rich subtype has an extremely rare incidence. Here we present the case of a 40 years old woman who presented with giant cell rich variant of extraskeletal osteosarcoma located in the subcutaneous plane of left thigh.

This is an Open Access (OA) journal, and articles are distributed under the terms of the [Creative Commons Attribution-NonCommercial-ShareAlike 4.0 License](https://creativecommons.org/licenses/by-nc-sa/4.0/), which allows others to remix, tweak, and build upon the work non-commercially, as long as appropriate credit is given and the new creations are licensed under the identical terms.

For reprints contact: reprint@ipinnovative.com

1. Introduction

Unlike osteosarcoma of bone in the younger age group, extraskeletal osteosarcoma (ESOS) are encountered in patients after 40 years. Subcutaneous ESOS may develop at a younger age compared to deep seated ESOS. Although majority of ESOS are reported in the extremities, subcutaneous ESOS can occur in other sites like trunk, scalp and abdominal wall. The etiology of ESOS is not completely known, proposed theories of development includes preceding trauma and radiation exposure. The overall survival of ESOS is poor, however survival rates of subcutaneous ESOS are comparably better than deep seated ESOS. The primary treatment involves surgical resection with wide resection margins and adjuvant chemoradiation.

2. Case Presentation

40 years old female presented with swelling over lateral aspect of left thigh for 6 months. Swelling was gradually

increasing in size and was associated with pain. On examination swelling was 6x4 cm in size, non-tender with restricted mobility. MRI showed subcutaneous well defined focal lesion along posterolateral aspect of left mid-thigh suggestive of malignant lesion (Figure 1). Fine needle aspiration cytology was done and smear findings are that of Soft tissue sarcoma with multinucleated giant cells. Wide local excision was done and specimen sent for histopathological examination.

Grossly received skin covered excision specimen, cut section of which showed a circumscribed grey white firm lesion with areas of haemorrhage and necrosis measuring 6x5x4.5cm (Figure 2). Microscopic examination showed an infiltrative neoplasm composed of oval to spindle cells arranged in diffuse sheets with numerous multinucleated giant cells in between. Individual tumour cells have moderate cytoplasm, pleomorphic hyperchromatic nucleus with bizarre forms. Osteoid formation and neoplastic bone formation by tumor cells seen (Figure 3). Mitosis 8-9 per mm². Areas of necrosis (<50%) and hemorrhage seen. Immunomarkers for SATB2 (Figure 4) and CDK4 were positive in tumour cells. MDM2 was negative. Proliferation

* Corresponding author.

E-mail address: sebinaasmi@gmail.com (Sebina Asmi A T).

index with Ki67 (Figure 5) was high (40%), hence the case was diagnosed as giant cell rich variant of ESOS.

Figure 1: Well defined lesion with heterogeneous post-contrast enhancement in MRI



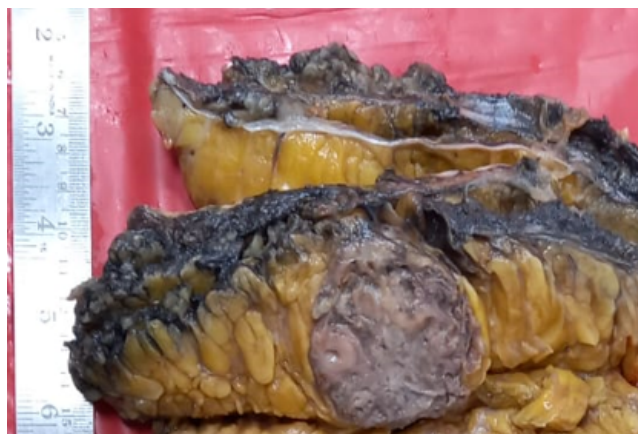

Figure 2: Well circumscribed grey white firm lesion with areas of necrosis

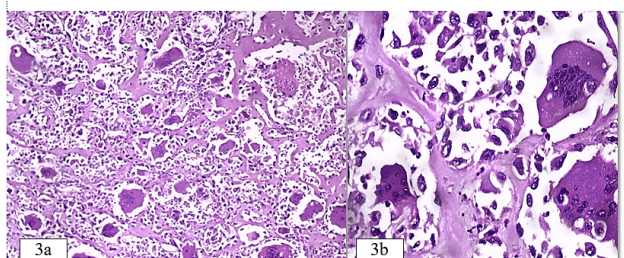

Figure 3: a & b: Diffuse sheets of pleomorphic tumor cell with multinucleated giant cells and osteoid formation H&E 10x and 40x

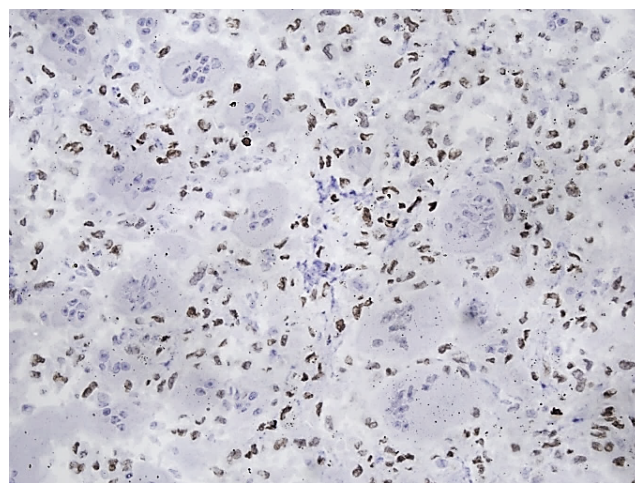

Figure 4: SATB2 strong diffuse nuclear positivity in tumour cells

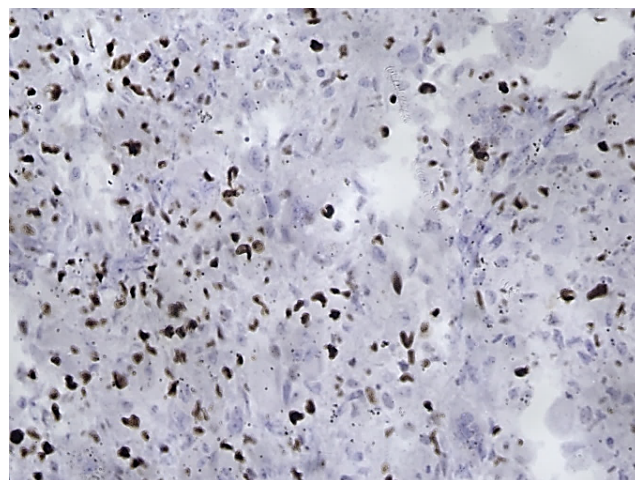

Figure 5: Ki 67 shows 40% positivity in hotspot

3. Discussion

Extraskeletal osteosarcoma (ESOS) is a rare soft tissue tumor, most often located in the deep soft tissues of the extremities. Common locations of ESOS are deep soft tissue of the thigh, upper extremity and retroperitoneum. ESOS occurring in the subcutaneous tissue is extremely rare, seen in <10% of the cases. Computed tomography (CT) and magnetic resonance imaging (MRI) are preferred radiological investigations in case of ESOS. CT may show central calcification within the lesion, but its absence does not exclude the diagnosis. In MRI lesion is hypointense on T1 weighted images and hyperintense on T2-weighted images. The primary treatment involves surgical resection with wide resection margins and adjuvant chemoradiation.¹

The histological variants of ESOS consist of osteoblastic variant, chondroblastic variant, fibroblastic variant, giant cell rich variant, telangiectatic variant, and small-cell variant, among which osteoblastic being the most common

subtype. Giant cell-rich osteosarcoma, is a rare variant of osteosarcoma. Giant cell rich osteosarcoma contains a large number of benign and malignant multinucleated osteoclastic giant cells. Giant cell rich osteosarcoma can easily be mistaken for giant cell tumour due to the histological similarity.² Special AT-rich sequence-binding protein 2 (SATB2) is a sensitive marker for osteoblastic lineage and is positive in malignant bone and soft-tissue tumors with osteoblastic differentiation or bone formation. In a study conducted by Conner and Hornick 89% cases of ESOS were positive for SATB2.³

Metastatic osteosarcoma has to be ruled out before making the diagnosis of primary ESOS. In our case, clinical examination and other investigations did not identify any other mass or lesion in bone and other organs. Primary ESOS has also be differentiated from radiotherapy-induced osteosarcoma. Development of osteosarcoma after radiation depends on factors like dosage of radiation, associated chemotherapy, age of the patient, and genetic susceptibility to oncogenesis. Majority of radiation induced osteosarcoma arise from bone, but radiation-induced extraskelatal osteosarcoma has also be reported. Our patient had no history of radiotherapy, thus excluded radiotherapy-induced ESOS.^{4,5}

ESOSs are generally present as large tumour masses with an average diameter of 9 cm. Tumour size is the most important prognostic factor, as the patients with lesions >5 cm have a bad prognosis.⁶ Giant cell rich ESOS has a poor prognosis, the overall 5 years survival rate is 25% to 66%.⁷ Local recurrence and metastasis are common, the lung is the most common site of metastasis and so the close follow up of the patient is necessary.⁸ Usually local recurrences and distant metastases are reported within 3 years. Role of other clinico-pathologic prognostic factors like histologic subtype, mitotic rates, cellularity, nuclear pleomorphism, tumour necrosis, initial treatment, and presence of metastases at diagnosis are under debate.^{9,10} The survival rates of subcutaneous ESOS are comparably better than deep seated tumours, may be due to earlier diagnosis and prompt treatment in case of the superficial lesion.¹¹

4. Conclusion

The giant cell rich variant of ESOS is a rare malignant mesenchymal tumour of the soft tissue. Clinico-radiological correlation, histopathological analysis and immunohistochemical testing help to confirm the diagnosis of this tumour. Due to high risk of recurrence and metastasis, early detection is critical for effective management. Surgery and chemotherapy are the standard treatment options and close monitoring of patients after

treatment is necessary.

5. Conflict of Interest

None.


6. Source of Funding

None.

References

1. Tamura T, Suzuki K, Yasuda T, Nogami S, Watanabe K, Kanamori M, et al. Extraskelatal osteosarcoma arising in the subcutaneous tissue of the lower leg: A case report and literature review. *Mol Clin Oncol*. 2018;9(3):287–92.
2. Chobpenthai T, Thanindratarn P. Giant Cell-Rich Variant of Extraskelatal Osteosarcoma Above the Patella – A Rare Case Study and Review of the Literature. *Biomed J Sci Tech Res*. 2019;19(5). doi:10.26717/BJSTR.2019.19.003369.
3. Sneha K, Joseph LD, Susruthan M, Ramya R. Subcutaneous extraskelatal osteosarcoma of the foot: A case report. *Sri Ramachandra J Health Sci*. 2021;1(1):25–7.
4. Saadaat R, Abdul-Ghafar J, Din NU, Haidary AM. Anal extraskelatal osteosarcoma in a man: a case report and review of the literature. *J Med Case Rep*. 2020;14(1):51. doi:10.1186/s13256-020-02365-.
5. Papalas JA, Wylie JD, Vollmer RT. Osteosarcoma after radiotherapy for prostate cancer. *Ann Diagn Pathol*. 2011;15(3):194–7.
6. Hoch M, Ali S, Agrawal S, Wang C, Khurana JS. Extraskelatal osteosarcoma: A case report and review of the literature. *J Radiol Case Rep*. 2013;7(7):15–23.
7. Torigoe T, Yazawa Y, Takagi T, Terakado A, Kurosawa H. Extraskelatal osteosarcoma in Japan: Multiinstitutional study of 20 patients from the Japanese musculoskeletal oncology group. *J Orthop Sci*. 2007;12(5):424–9.
8. Aden D, Zaheer S, Ranga S. Giant cell variant of extraskelatal osteosarcoma. *Arch Med Health Sci*. 2023;11(2):281–3.
9. Hussain MI, Al-Akeely MH, Alam MK, Jasser NA. Extraskelatal osteosarcoma, telangiectatic variant arising from the small bowel mesen tery. *Saudi Med J*. 2011;32(9):958–61.
10. Oh SJ, Chang HK. Unusual giant cell-rich variant of extraskelatal osteosarcoma in the mesentery of small intestine. *Int J Clin Exp Pathol*. 2017;10(11):11225–9.
11. Healy C, Kahn LB, Kenan S. Subcutaneous extraskelatal osteosarcoma of the forearm: A case report and review of the literature. *Skeletal Radiol*. 2016;45(9):1307–11.

Author biography

Sebina Asmi A T, Assistant Professor  <https://orcid.org/0000-0002-5013-4029>

P S Jayalakshmy, Professor

Aysha Shaheeda, Junior Resident

Cite this article: Sebina Asmi A T, Jayalakshmy PS, Shaheeda A. Giant cell rich variant of extraskelatal osteosarcoma: A rare case report. *IP J Diagn Pathol Oncol* 2024;9(3):173-175.